

DERMASAYER CASE STUDY

CASE STUDY

BOYD MEMORIAL NURSING HOME, CARROLLTON, IL

■ BY ANITA ADAMS RN, CWCN



DERMASAYER SHIN TUBES

66418

Due to agitation and mental confusion, this resident started banging his legs against the metal bars of the recliner in 9/07 creating multiple skin tears.

BEFORE USING DERMASAYER SHIN TUBES



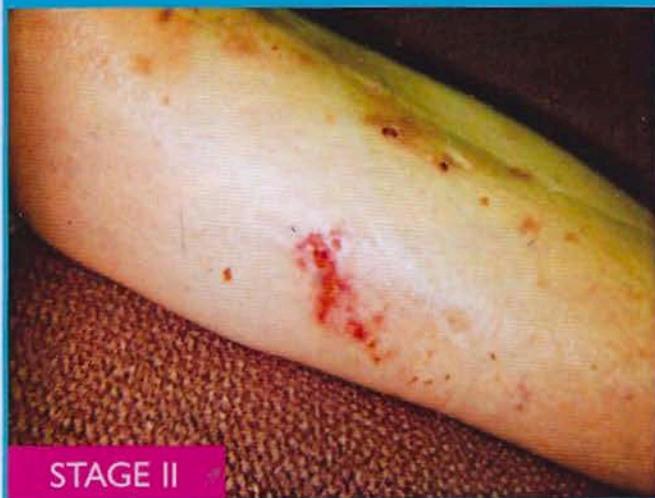

STAGE II

SEPT. 25, 2007: Stage II (2 cm x 0.5 cm)

AFTER 9 DAYS USING DERMASAYER SHIN TUBES



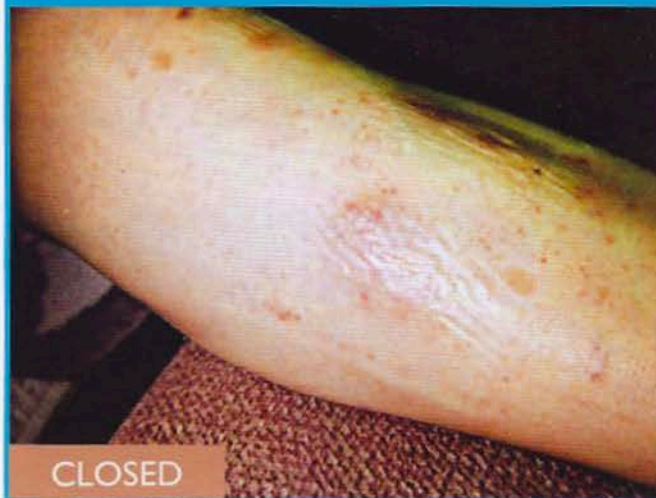

CLOSED

OCT 4, 2007: Closed

BEFORE USING DERMASAYER SHIN TUBES



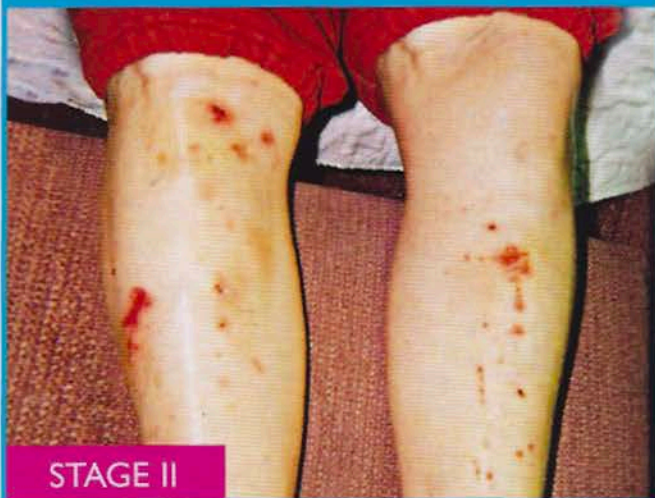

STAGE II

SEPT. 25, 2007: Three openings, the largest on lower right leg (Stage II, 2 cm x 0.5 cm)

AFTER 13 DAYS USING DERMASAYER SHIN TUBES



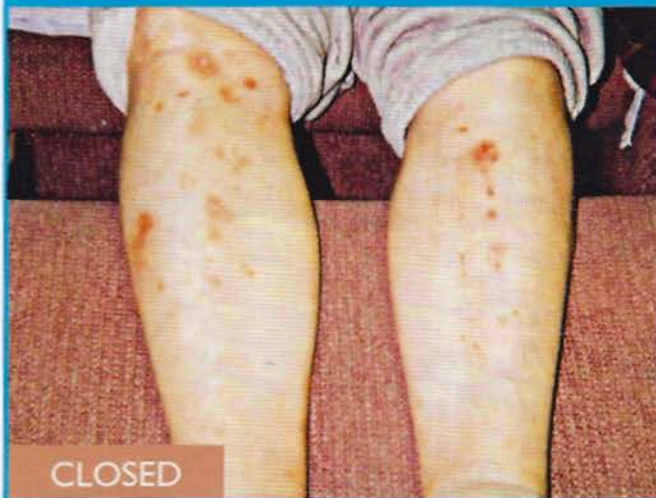

CLOSED

OCT 10, 2007: Follow-up: All skin tears closed with no new openings.